# **Ultrasonography in Multiple Pregnancies**

Masahiko Nakata

Department of Obstetrics and Gynecology and Perinatal Care Center, Tokuyama Central Hospital Shunan, Japan

**Correspondence:** Masahiko Nakata, Department of Obstetrics and Gynecology and Perinatal Care Center, Tokuyama Central Hospital, 1-1 Kouda-cho, Shunan, 745-8522, Japan, Phone: +81-834-28-4411, Fax: +81-834-29-2579, e-mail: masahiko.nakata@tokuchuhp.jp

#### ABSTRACT

Multiple pregnancies have a higher risk of both maternal and fetal prognosis. Accurate diagnosis of chorionicity and amnionicity plays an important role for optical perinatal management. In monochorionic pregnancies, there may be several unique pathological complications derived from vascular anastomoses on monochorionic placentation. Twin-twin transfusion, twin-reversed arterial perfusion sequence and single fetal demise have several issues on both perinatal prognosis and management. Recent investments of medical instruments have allowed intervention during prenatal period, such as fetoscopic laser photocoagulation of communicating vessels. These interventions provide more favorable perinatal prognosis. Another risk in multiple pregnancies is congenital anomaly, which is apparently higher than in singleton pregnancy. Therefore, detailed ultrasound examination is necessary for optical management.

Keywords: Multiple pregnancies, Chorionicity, Twin-twin transfusion syndrome, Fetal therapy.

# DETERMINATION OF CHORIONICITY AND AMNIONICITY

Accurate determination of chorionicity is essential for optimal management of multiple pregnancies. Monochorionic (MC) twin pregnancies have a significant higher risk of either perinatal death or neurologic disability because of specific complications, such as twin-twin transfusion syndrome (TTTS) or intrauterine death of a co-twin compared to dichorionic (DC) twin pregnancies. It has been reported that MC twins have an approximately three- to five-fold increased perinatal morbidity<sup>1,2</sup> and a five-fold increased fetal or prenatal loss.<sup>3,4</sup>

Most reliable time to determine chorionicity is earlier in the first trimester, between 6 and 9 weeks of gestation.<sup>5</sup> Thick dividing membrane, generally 2 mm or greater, supports a presumed diagnosis of dichorionicity (Fig. 1A). In contrast, a dividing membrane is so thin that it may not be seen in MC pregnancies (Fig. 1B). In the second and third trimesters, however, measurement of membrane thickness has poor intraobserver and interobserver variability in determining chorionicity,<sup>6</sup> because the chorion regress as the pregnancy progresses. If later in the first trimester, the lambda or twin peak sign is useful to determine DC placentation (Fig. 2), which represents the triangular portion of placenta insinuating between two amniotic layers in DC placentation. On the other hand, thin dividing membrane perpendicular to placenta is seen in MC placentation, which is called 'T' sign. In the second trimester, discordant gender confirms dizygosity and DC placentation except in rare cases.<sup>7</sup>

Determination of amnionicity is more complicated. A single amniotic cavity, a single placenta and two umbilical cord insertions are a characteristic sign in monoaminiotic twin, but detection of clear dividing membrane is nothing unusual in the

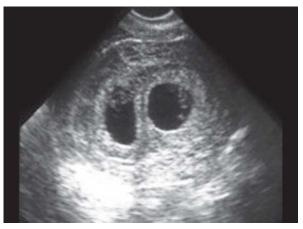

Fig. 1A: Early stage of dichorionic pregnancies. Thick dividing membrane is visible

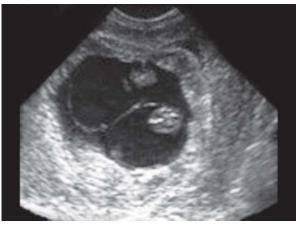

Fig. 1B: Early stage of monochorionic pregnancies. Only thin amniotic membranes are visible

Donald School Journal of Ultrasound in Obstetrics and Gynecology, January-March 2011;5(1):61-64

### Masahiko Nakata

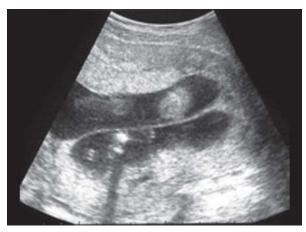

Fig. 2: Twin peak sign, typical feature of dichorionic pregnancies, at 14 weeks of gestation

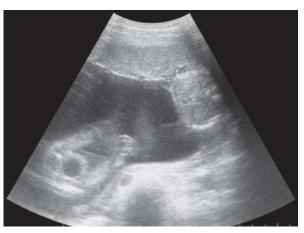

Fig. 3: Typical feature of twin-twin transfusion syndrome. Donor twin is present just below placenta due to oligohydramnios. Recipient sac is enlarged by polyhydramnios. Dividing amniotic membrane is unclear because of collapsed donor sac

early first trimester. Although number of yolk sac was once considered as certain evidence for amnionicity,<sup>8</sup> it has been recognized that the presence of two yolk sacs does not confirm diamniotic twins.<sup>9,10</sup> The diagnosis of amnionicity should be made only following a careful search for a dividing amniotic membrane.

## **Unique Complications of Monochorionicity**

In nearly all of MC twins, vascular anastomoses between two placental teritories are present. Although most of these vascular communications are hemodynamically balanced, some develop significant pathological patterns. One is TTTS and the other is twin reversed-arterial perfusion (TRAP) sequence.

## Twin-twin Transfusion Syndrome (TTTS)

TTTS occurs in approximately 10% of MC twin pregnancies, and carries a high risk of perinatal morbidity and mortality.<sup>11,12</sup> The precise etiology of TTTS remains uncertain, although unbalanced blood flow between two fetuses via placental vascular anastomoses, resulting from a net transfusion of blood flow from the donor twin to the recipient twin, attributes the pathophysiology of TTTS. If left untreated, perinatal mortality rates reach 90%.<sup>13</sup> As fetoscopic laser photocoagulation of placental vascular communicating vessels has evoked as the best therapeutic option in TTTS with significant perinatal outcomes,<sup>14-17</sup> appropriate diagnosis and management is important.

Diagnosis of TTTS is based on standard criteria by Quintero et al<sup>18</sup>: MC twin pregnancy and presence of a polyhydramnios in the recipient's sac (maximum vertical pocket (MVP) > 8 cm) and oligohydramnios in the donor's sac (< 2 cm) (Fig. 3). If diagnosed as TTTS by both MVPs, additional Doppler studies in the umbilical artery, ductus venosus and umbilical vein are necessary for staging (Figs 4A and B). Absence or presence of hydrops fetalis in the recipient should also be assessed (Fig. 5).

- Stage 1: Oligo/polyhydramnios sequence only with bladder visualized in the donor twin
- Stage 2: Bladder not visualized in the donor twin

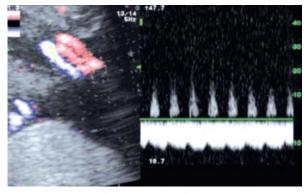

Fig. 4A: Doppler waveforms in the donor fetus complicated with twintwin transfusion syndrome stage 3. Absent end-diastolic flow in the umbilical artery and pulsatile waveform in the umbilical vein

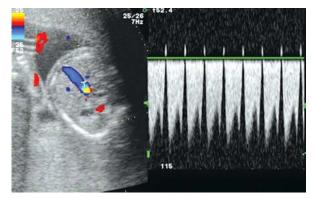

Fig. 4B: Doppler waveforms in the recipient fetus complicated with twin-twin transfusion syndrome stage 3. Reversed flow in the ductus venosus

- Stage 3: Critically abnormal Dopplers—absent or reversed diastolic flow in the donor umbilical artery, pulsatile venous or reverse flow in the ductus venosus
- Stage 4: Hydrops in either twin
- Stage 5: Demise of one or both twins.

62

# DSJUOG

Ultrasonography in Multiple Pregnancies

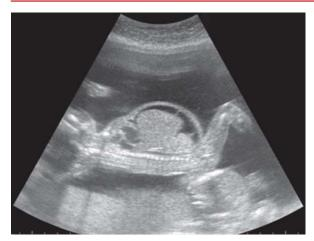

Fig. 5: Longitudinal view of hydropic recipient twin

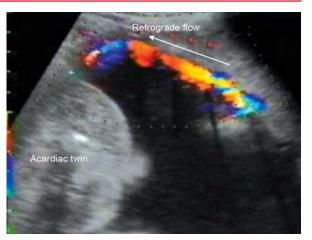

Fig. 6: Retrograde blood flow through an artery-to-artery anastomosis from a pump twin to an acardiac twin

Abnormal Doppler findings are associated with adverse outcome in TTTS. In particular, the donor fetus with preoperative absent or reversed end-diastolic flow in the umbilical artery has been considered to be a significant risk factor for intrauterine fetal demise in donors after laser surgery, in which the rate is up to 75%.<sup>19-22</sup>

### Twin Reversed-Arterial Perfusion (TRAP) Sequence

TRAP sequence is a rare and compromised complication in MC pregnancies, which affects about one in 35,000 births.<sup>23</sup> Retrograde blood flow through an artery-to-artery anastomosis from a pump twin to an acardiac twin, returning through a venous-to-venous anastomosis into the pump twin, is mainly involved to develop the syndrome<sup>24</sup> (Fig. 6). Increased cardiac output in the pump twin caused by extraperfusion into the acardiac twin can lead to severe clinical manifestations, such as hydrops fetalis or progressive polyhydramnios, resulting in poor perinatal outcomes.

## **Intrauterine Death of One Twin**

Intrauterine death of one twin in MC twin pregnancies is associated with an increased mortality and morbidity of the cotwin.<sup>25</sup> Perimortem feto-fetal blood transfusion and subsequent severe anemia in a surviving fetus around the time of single intrauterine death of co-twin have been considered to be a possible mechanism for the undesirable prognosis of the surviving fetus, which is called feto-fetal hemorrhage.<sup>3</sup> Mari et al<sup>26</sup> reported that middle cerebral artery peak systolic velocity (MCA-PSV) is reliable for predicting the severity of fetal anemia. Several investigators also have shown that MCA-PSV is useful to predict levels of fetal hemoglobin or hematocrit in cases of fetal anemia caused by exsanguinations of surviving fetus, such as fetomaternal hemorrhage<sup>27</sup> or single fetal demise in MC pregnancy.<sup>28</sup> It is, therefore, suggested that serial monitoring of MCA-PSV is useful to evaluate the anemic status of the surviving fetus in MC twin pregnancy complicated with single fetal demise. If survivig fetus suffers from severe anemia,

ultrasound-guided intrauterine rescue transfusion can be a useful intervention to improve surviving co-twin.<sup>29</sup>

## **Congenital Malformations**

As multiple pregnancies have a significant higher rate of congenital malformations compared with singleton pregnancy, detailed ultrasound examination is necessary. About 2% of major or 4% of minor malformations was reported in twin pregnancies.<sup>30,31</sup> Monozygotic twin is associated with midline defects<sup>32</sup> and cardiovascular defects.<sup>33,34</sup> Antenatal ultrasound is useful to detect congenital anomaly.<sup>35,36</sup>

# REFERENCES

- Dube J, Dodds L, Armson BA. Does chorionicity or zygosity predict adverse perinatal outcomes in twins? Am J Obstet Gynecol Mar 2002;186(3):579-83.
- Bajoria R, Kingdom J. The case for routine determination of chorionicity and zygosity in multiple pregnancy. Prenat Diagn Dec 1997;17(13):1207-25.
- Sebire NJ, Snijders RJ, Hughes K, Sepulveda W, Nicolaides KH. The hidden mortality of monochorionic twin pregnancies. British Journal of Obstetrics and Gynaecology Oct 1997;104(10): 1203-07.
- Sperling L, Kiil C, Larsen LU, Qvist I, Schwartz M, Jorgensen C, et al. Naturally conceived twins with monochorionic placentation have the highest risk of fetal loss. Ultrasound Obstet Gynecol Oct 2006;28(5):644-52.
- Bora SA, Papageorghiou AT, Bottomley C, Kirk E, Bourne T. Reliability of transvaginal ultrasonography at 7-9 weeks' gestation in the determination of chorionicity and amnionicity in twin pregnancies. Ultrasound Obstet Gynecol Oct 2008; 32(5):618-21.
- Stagiannis KD, Sepulveda W, Southwell D, Price DA, Fisk NM. Ultrasonographic measurement of the dividing membrane in twin pregnancy during the second and third trimesters: A reproducibility study. Am J Obstet Gynecol Nov 1995; 173(5):1546-50.
- Souter VL, Kapur RP, Nyholt DR, Skogerboe K, Myerson D, Ton CC, et al. A report of dizygous monochorionic twins. The New England Journal of Medicine Jul 10 2003;349(2):154-58.

Donald School Journal of Ultrasound in Obstetrics and Gynecology, January-March 2011;5(1):61-64

#### Masahiko Nakata

- Bromley B, Benacerraf B. Using the number of yolk sacs to determine amnionicity in early first trimester monochorionic twins. J Ultrasound Med Jun 1995;14(6):415-19.
- Shen O, Samueloff A, Beller U, Rabinowitz R. Number of yolk sacs does not predict amnionicity in early first-trimester monochorionic multiple gestations. Ultrasound Obstet Gynecol. Jan 2006;27(1):53-55.
- Murakoshi T, Ishii K, Matsushita M, Shinno T, Naruse H, Torii Y. Monochorionic monoamniotic twin pregnancies with two yolk sacs may not be a rare finding: A report of two cases. Ultrasound Obstet Gynecol Jun 8 2010.
- Mari G, Roberts A, Detti L, Kovanci E, Stefos T, Bahado-Singh RO, et al. Perinatal morbidity and mortality rates in severe twintwin transfusion syndrome: Results of the International Amnioreduction Registry. Am J Obstet Gynecol Sep 2001; 185(3):708-15.
- Gonsoulin W, Moise KJ (Jr), Kirshon B, Cotton DB, Wheeler JM, Carpenter RJ (Jr). Outcome of twin-twin transfusion diagnosed before 28 weeks of gestation. Obstetrics and gynecology Feb 1990;75(2):214-16.
- Saunders NJ, Snijders RJ, Nicolaides KH. Therapeutic amniocentesis in twin-twin transfusion syndrome appearing in the second trimester of pregnancy. Am J Obstet Gynecol Mar 1992;166(3):820-24.
- Hecher K, Plath H, Bregenzer T, Hansmann M, Hackeloer BJ. Endoscopic laser surgery versus serial amniocenteses in the treatment of severe twin-twin transfusion syndrome. Am J Obstet Gynecol Mar 1999;180(3 Pt 1):717-24.
- Quintero RA, Dickinson JE, Morales WJ, Bornick PW, Bermudez C, Cincotta R, et al. Stage-based treatment of twintwin transfusion syndrome. Am J Obstet Gynecol 2003;188(5):1333-40.
- Senat MV, Deprest J, Boulvain M, Paupe A, Winer N, Ville Y. Endoscopic laser surgery versus serial amnioreduction for severe twin-to-twin transfusion syndrome. The New England Journal of Medicine Jul 8 2004;351(2):136-44.
- Nakata M, Murakoshi T, Sago H, Ishii K, Takahashi Y, Hayashi S, et al. Modified sequential laser photocoagulation of placental communicating vessels for twin-twin transfusion syndrome to prevent fetal demise of the donor twin. J Obstet Gynaecol Res Aug 2009;35(4):640-47.
- Quintero RA, Morales WJ, Allen MH, Bornick PW, Johnson PK, Kruger M. Staging of twin-twin transfusion syndrome. J Perinatol 1999;19(8 Pt 1):550-55.
- Ville Y, Hecher K, Gagnon A, Sebire N, Hyett J, Nicolaides K. Endoscopic laser coagulation in the management of severe twintwin transfusion syndrome. British Journal of Obstetrics and Gynaecology Apr 1998;105(4):446-53.
- Martinez JM, Bermudez C, Becerra C, Lopez J, Morales WJ, Quintero RA. The role of Doppler studies in predicting individual intrauterine fetal demise after laser therapy for twin-twin transfusion syndrome. Ultrasound Obstet Gynecol 2003; 22(3):246-51.
- Cavicchioni O, Yamamoto M, Robyr R, Takahashi Y, Ville Y. Intrauterine fetal demise following laser treatment in twin-twin transfusion syndrome. Bjog 2006;113(5):590-94.

- 22. Ishii K, Hayashi S, Nakata M, Murakoshi T, Sago H, Tanaka K. Ultrasound assessment prior to laser photocoagulation for twintwin transfusion syndrome for predicting intrauterine fetal demise after surgery in Japanese patients. Fetal Diagn Ther Nov 28 2006; 22(2):149-54.
- James WH. A note on the epidemiology of acardiac monsters. Teratology Oct 1977;16(2):211-16.
- Van Allen MI, Smith DW, Shepard TH. Twin reversed arterial perfusion (TRAP) sequence: A study of 14 twin pregnancies with acardius. Seminars in Perinatology Oct 1983;7(4): 285-93.
- Fusi L, Gordon H. Twin pregnancy complicated by single intrauterine death. Problems and outcome with conservative management. British Journal of Obstetrics and Gynaecology Jun 1990;97(6):511-16.
- 26. Mari G, Deter RL, Carpenter RL, Rahman F, Zimmerman R, Moise KJ (Jr), et al. Noninvasive diagnosis by Doppler ultrasonography of fetal anemia due to maternal red-cell alloimmunization. Collaborative group for Doppler assessment of the blood velocity in anemic fetuses. N Engl J Med 6 Jan 2000;342(1):9-14.
- Sueters M, Arabin B, Oepkes D. Doppler sonography for predicting fetal anemia caused by massive fetomaternal hemorrhage. Ultrasound Obstet Gynecol Aug 2003;22(2): 186-89.
- Senat MV, Loizeau S, Couderc S, Bernard JP, Ville Y. The value of middle cerebral artery peak systolic velocity in the diagnosis of fetal anemia after intrauterine death of one monochorionic twin. Am J Obstet Gynecol Nov 2003; 189(5):1320-24.
- 29. Nakata M, Sumie M, Murata S, Miwa I, Kusaka E, Sugino N. A case of monochorionic twin pregnancy complicated with intrauterine single fetal death with successful treatment of intrauterine blood transfusion in the surviving fetus. Fetal Diagn Ther 21 Sep 2006;22(1):7-9.
- Cameron AH, Edwards JH, Derom R, Thiery M, Boelaert R. The value of twin surveys in the study of malformations. Eur J Obstet Gynecol Reprod Biol Feb 1983;14(5):347-56.
- Kohl SG, Casey G. Twin gestation. Mt Sinai J Med Nov-Dec 1975;42(6):523-39.
- Schinzel AA, Smith DW, Miller JR. Monozygotic twinning and structural defects. J Pediatr Dec 1979;95(6):921-30.
- Hardin J, Carmichael SL, Selvin S, Lammer EJ, Shaw GM. Increased prevalence of cardiovascular defects among 56,709 California twin pairs. Am J Med Genet A May 2009; 149A(5):877-86.
- Bahtiyar MO, Dulay AT, Weeks BP, Friedman AH, Copel JA. Prevalence of congenital heart defects in monochorionic/ diamniotic twin gestations: A systematic literature review. J Ultrasound Med Nov 2007;26(11):1491-98.
- Edwards MS, Ellings JM, Newman RB, Menard MK. Predictive value of antepartum ultrasound examination for anomalies in twin gestations. Ultrasound Obstet Gynecol Jul 1995;6(1): 43-49.
- Campbell KH, Copel JA, Ozan Bahtiyar M. Congenital heart defects in twin gestations. Minerva Ginecol Jun 2009;61(3): 239-44.