# Three-dimensional Ultrasound for Assessing Uterine Pathology

#### Juan Luis Alcázar

Department of Obstetrics and Gynecology, Clínica Universitaria de Navarra, University of Navarra, School of Medicine Pamplona, Spain

Correspondence: Dr Juan Luis Alcázar, Department of Obstetrics and Gynecology, Avenida Pio XII, 36 31008 Pamplona, Spain Tel: 34-948-255400, Fax: 34-948-296500, e-mail: jlalcazar@unav.es

**Abstract:** Two-dimensional ultrasound is commonly used for assessing uterine pathology. Three-dimensional ultrasound is a new imaging modality, which is being introduced into clinical practice. The aim of this paper is addressing the current status of three-dimensional ultrasound in the assessment of uterine pathology.

Keywords: Three-dimensional ultrasound, uterus.

## INTRODUCTION

Two-dimensional ultrasound (2DUS) is commonly used for assessing uterine and endometrial pathology. This technique is widely used as a first line imaging technique in women with suspected uterine pathology and its role for diagnosing different uterine and endometrial anomalies has been well-established. It has been shown that this technique is useful in the diagnosis of some kinds of uterine congenital malformations, fibroids, adenomyosis and endometrial polyps.<sup>1-3</sup>

Endometrial thickness measurement is an easy, simple and reproducible technique that is useful for distinguishing those patients with and without endometrial pathology.<sup>4</sup> This technique has shown a high sensitivity for detecting endometrial lesions<sup>5,6</sup> but it is not specific.<sup>7</sup>

The use of pulsed and color Doppler ultrasound is controversial.<sup>8,9</sup> Some authors have advocated the use of power Doppler blood flow mapping of the endometrium in order to increase the specificity of ultrasound.<sup>10</sup> However, this latter technique has been shown to be reproducible only when performed by experienced examiners.<sup>11</sup>

Three-dimensional ultrasound (3DUS) has become recently available for clinical practice.<sup>12</sup> This technique allows unique ways for assessing the uterus and the endometrium as reported in another article of this journal issue. On the other hand, several studies have demonstrated that 3DUS is highly reproducible for measuring endometrial volume and vascularity.<sup>13-16</sup>

In the present article, I shall review current evidence about the role of 3DUS for assessing uterine and endometrial pathology.

## **CONGENITAL UTERINE MALFORMATIONS**

Although conventional 2DUS has shown the capacity to discriminate among different types of uterine anomalies<sup>17</sup> it is highly dependent on the expertise of the examiner<sup>18</sup> and limited in its ability to obtain the coronal plane of the uterus in most cases.

Several studies have demonstrated the advantages of 3DUS.

Jurkovic and colleagues compared 2DUS, 3DUS and hysterosalpingography (HSG) for diagnosing congenital uterine malformations. They used HSG as gold standard and found that 3DUS was more accurate than 2DUS for diagnosing arcuate uterus and had a higher positive predictive value for diagnosing major anomalies, especially for differentiating subseptated and bicornuate uteri.<sup>19</sup>

Raga and coworkers evaluated the diagnostic accuracy of 3DUS for diagnosing congenital uterine anomalies using laparoscopy and HSG as gold standard. They found that 3D-US correctly classified 92% of all anomalies.<sup>20</sup> Wu and colleagues performed a similar study, but using laparoscopy and hysteroscopy as gold standard. They were able to detect septated uterus in 92% and 100% for bicornuate uteri.<sup>21</sup>

In our experience, 3DUS is more accurate than 2DUS for diagnosing arcuate, subseptated, septated and bicornuate uteri, but not for didelphys (Figs 1 to 3). We also found that 3DUS is very useful to determine the dimensions of uterine septum, which may provides very useful information to surgeons during hysteroscopy.

Furthermore, Salim and coworkers have recently demonstrated that 3DUS is a reproducible method for diagnosing and discriminating congenital uterine anomalies.<sup>22</sup>

The potential clinical value of using 3DUS for diagnosing congenital uterine anomalies has been shown in two studies, which found that screening uterine malformations by means of 3DUS may improve reproductive outcomes.<sup>23,24</sup>

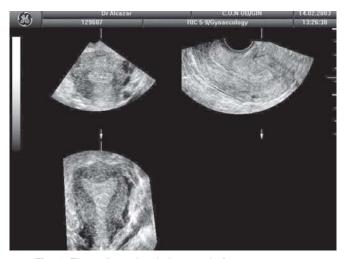

Fig. 1: Three-dimensional ultrasound of an arcuate uterus

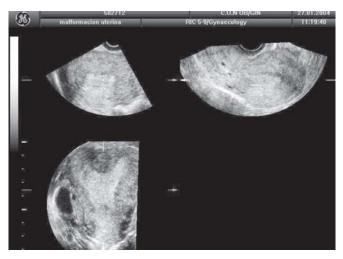

Fig. 2: Three-dimensional ultrasound of a subseptated uterus

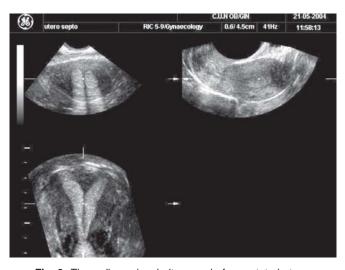

Fig. 3: Three-dimensional ultrasound of a septated uterus

# UTERINE CAVITY AND SONOHYSTEROGRAPHY

Saline infusion sonohysterography (SIS) has been demonstrated to be a very useful tool for diagnosing intrauterine abnormalities.<sup>25,26</sup> However, the possibility to assess the uterine cavity by three-dimensional ultrasound has raised a lot of interest among clinicians.

Several authors have tried to answer the question whether 3DSIS would add useful information to 2DSIS (Fig. 4).

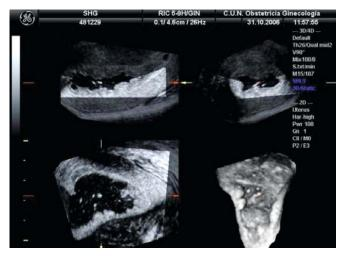

Fig. 4: Three-dimensional sonohysterography depicting a case of endometrial polyps

Lev-Toaff and colleagues found that 3DSIS added valuable information to 2DSIS in 69% of their cases and in 92% of the cases when compared to HSG.<sup>27</sup> However, their sample size was small. The advantages were found in confirming suggestive findings on 2DSIS or HSG and in establishing the location, number and attachments of endometrial polyps, submucous fibroids and adhesions.

Sylvestre et al evaluated the diagnostic accuracy of 3DSIS for diagnosing intrauterine lesions in 209 infertile women. They found that, when compared to hysteroscopy, 3DSIS had a sensitivity of 100% and a positive predictive value of 92%. However, these figures were not different from those for 2D-SIS (98% and 95%, respectively).<sup>28</sup>

De Kroon and coworkers compared 3DSIS versus 2DSIS in 49 patients suspected of having intrauterine abnormalities. They concluded that, overall, 2DSIS and 3DSIS had similar performance, but 3DSIS added "relevant clinical" information in 7% of their patients.<sup>29</sup>

Recently Ghate and co-workers have found similar results.  $^{\rm 30}$ 

However, three-dimensional ultrasound has been shown to be very useful for assessing submucous myomas. Salim and colleagues compared 3DSIS with hysteroscopy for classifying submucous fibroids. They found that agreement between both techniques was high (kappa value: 0.80).<sup>31</sup> Furthermore, the same group of investigators has reported that 3DSIS is reproducible for determining the degree of protrusion of submucous myomas into the uterine cavity.<sup>32</sup>

Leone and colleagues reported similar findings.<sup>33</sup>

Muniz and co-workers reported that 3D power Doppler ultrasound accurately depicts fibroid vascularity and in some cases reveals collateral flow not depicted by angiography. They also found that this technique could be useful for predicting results of uterine artery embolization as treatment of uterine fibroids.<sup>34</sup>

## ENDOMETRIAL PATHOLOGY IN POSTMENOPAUSAL BLEEDING

Gruboeck et al reported that the assessment of endometrial volume in women with postmenopausal bleeding was more accurate than endometrial thickness measurement for detecting endometrial pathology.<sup>35</sup>

Bonilla-Musoles and coworkers reported that 3DUS improved the diagnostic accuracy of ultrasound to determine myometrial and cervical invasion in endometrial carcinoma.<sup>36</sup> Similar findings have been showed by Su et al.<sup>37</sup>

Kurjak et al reported that the use of 3DUS provided higher sensitivity than conventional ultrasound for detecting endometrial cancer (89% compared to 67%, respectively).<sup>38</sup>

More recently, Mansour et al compared endometrial volume and thickness in a series of 170 women with postmenopausal bleeding. These authors reported that the best cut-off for endometrial volume was 1.35 mL with a sensitivity of 100% and a false-positive rate of 29%.<sup>39</sup> Odeh et al reported that the best cut-off for endometrial volume was 3.56 mL with a sensitivity of 93% and a specificity of 36%.<sup>40</sup>

A recent retrospective study from our group in a series of endometrial hyperplasia and endometrial cancer has shown that endometrial volume in endometrial cancer trends to be higher than in endometrial hyperplasia.<sup>41</sup>

Regarding the assessment of endometrial vascularization by 3D-PDA, Odeh et al<sup>40</sup> and Mercé et al<sup>41</sup> observed that 3D vascular indexes are higher in endometrial cancer as compared with endometrial hyperplasia.

3D-PDA has been reported to be useful for detecting abnormal vascularization in a case of uterine carcinosarcoma.<sup>42</sup>

## CONCLUSIONS

Three-dimensional sonography is a new diagnostic imaging technique for assessing uterine and endometrial pathology. It offers unique ways for assessing this pathology. It is reproducible and preliminary data are encouraging, but further research is needed.

#### REFERENCES

- 1. Puscheck EE, Cohen L. Congenital malformations of the uterus: the role of ultrasound. Semin Reprod Med 2008;26:223-31.
- McLucas B. Diagnosis, imaging and anatomical classification of uterine fibroids. Best Pract Res Clin Obstet Gynaecol 2008;22:627-42.
- Dueholm M, Lundorf E. Transvaginal ultrasound or MRI for diagnosis of adenomyosis. Curr Opin Obstet Gynecol 2007;19:505-12.
- Alcazar JL, Zornoza A. Transvaginal ultrasonographic measurement of endometrial thickness: An intra-observer and interobserver reproducibility study. Radiography 2001;7:101-04.
- Smith-Bindman R, Kerlikowske K, Feldstein VA, et al. Endovaginal ultrasound to exclude endometrial cancer and other endometrial abnormalities JAMA 1998;280:1510-17.
- Gupta JK, Chien PF, Voit D, Clark TJ, Khan KS. Ultrasonographic endometrial thickness for diagnosing endometrial pathology in women with postmenopausal bleeding: A meta-analysis. Acta Obstet Gynecol Scand 2002;81:799-816.
- Chan FY, Chau MT, Pun TC et al. Limitations of transvaginal sonography and color Doppler imaging in the differentiation of endometrial carcinoma from benign lesions. J Ultrasound Med 1994;13:623-28.
- Aleem F, Predanic M, Calame R, Moukhtar M, Pennisi J. Transvaginal color and pulsed Doppler sonography of the endometrium: A possible role in reducing the number of dilatation and curettage procedures. J Ultrasound Med 1995;14:139-45.
- Sheth S, Hamper UM, McCollum ME, Caskey CI, Rosenshein NB, Kurman RJ. Endometrial blood flow analysis in postmenopausal women: Can it help differentiate benign from malignant causes of endometrial thickening? Radiology 1995;195:661-65.
- Alcázar JL, Castillo G, Mínguez JA, Galán MJ. Endometrial blood flow mapping using transvaginal power Doppler sonography in women with postmenopausal bleeding and thickened endometrium. Ultrasound Obstet Gynecol 2003;21:583-88.
- Alcázar JL, Ajossa S, Floris S, Bargellini R, Gerada M, Guerriero S. Reproducibility of endometrial vascular patterns in endometrial disease as assessed by transvaginal power Doppler sonography in women with postmenopausal bleeding. J Ultrasound Med 2006;25:159-63.
- Alcazar JL. Three-dimensional ultrasound in Gynecology: Current status and future perspectives. Curr Women's Health Rev 2005;1:1-14.
- Raine-Fenning N, Campbell B, Collier J, Brincat M, Johnson I. The reproducibility of endometrial volume acquisition and measurement with the VOCAL-imaging program. Ultrasound Obstet Gynecol 2002;19:69-75.
- Raine-Fenning NJ, Campbell BK, Clewes JS, Kendall NR, Johnson IR. The reliability of virtual organ computer-aided analysis (VOCAL) for the semiquantification of ovarian, endometrial and subendometrial perfusion. Ultrasound Obstet Gynecol 2003;22:633-39.
- Alcázar JL, Mercé LT, Manero MG, Bau S, López-García G. Endometrial volume and vascularity measurements by transvaginal 3-dimensional ultrasonography and power Doppler

angiography in stimulated and tumoral endometria: An interobserver reproducibility study. J Ultrasound Med 2005;24:1091-98.

- 16. Mercé LT, Alcázar JL, Engels V, Troyano J, Bau S, Bajo JM. Endometrial volume and vascularity measurements by transvaginal three-dimensional ultrasonography and power Doppler angiography in stimulated and tumoral endometria: Intraobserver reproducibility. Gynecol Oncol 2006;100:544-50.
- Nicolini U, Bellotti M, Bonazzi B, Zamberletti D, Candiani GB. Can ultrasound be used to screen uterine malformations? Fertil Steril 1987;47:89-93.
- Randolph JF Jr, Ying YK, Maier DB, Schmidt CL, Riddick DH, Randolph JR Jr. Comparison of real-time ultrasonography, hysterosalpingography, and laparoscopy/hysteroscopy in the evaluation of uterine abnormalities and tubal patency. Fertil Steril 1986;46:828-32.
- Jurkovic D, Geipel A, Gruboeck K, Jauniaux E, Natucci M, Campbell S. Three-dimensional ultrasound for the assessment of uterine anatomy and detection of congenital anomalies: A comparison with hysterosalpingography and two-dimensional sonography. Ultrasound Obstet Gynecol 1995;5:233-37.
- Raga F, Bonilla-Musoles F, Blanes J, Osborne NG. Congenital Mullerian anomalies: Diagnostic accuracy of three-dimensional ultrasound. Fertil Steril 1996;65:523-28.
- Wu MH, Hsu CC, Huang KE. Detection of congenital mullerian duct anomalies using three-dimensional ultrasound. J Clin Ultrasound 1997;25:487-92.
- Salim R, Woelfer B, Backos M, Regan L, Jurkovic D. Reproducibility of three-dimensional ultrasound diagnosis of congenital uterine anomalies. Ultrasound Obstet Gynecol 2003;21:578-82.
- Woelfer B, Salim R, Banerjee S, Elson J, Regan L, Jurkovic D. Reproductive outcomes in women with congenital uterine anomalies detected by three-dimensional ultrasound screening. Obstet Gynecol 2001;98:1099-103.
- Kupesic S, Kurjak A, Skenderovic S, Bjelos D. Screening for uterine abnormalities by three-dimensional ultrasound improves perinatal outcome. J Perinat Med 2002;30:9-17.
- 25. Weinraub Z, Maymon R, Shulman A, Bukovsky J, Kratochwil A, Lee A, Herman A. Three-dimensional saline contrast hysterosonography and surface rendering of uterine cavity pathology. Ultrasound Obstet Gynecol 1996;8:277-82.
- Sabbagha RE. The endometrium and the role of three-dimensional sonohysterography. Ultrasound Rev Obstet Gynecol 2001;1: 72-84.
- Lev-Toaff AS, Pinheiro LW, Bega G, Kurtz AB, Goldberg BB. Three-dimensional multiplanar sonohysterography: Comparison with conventional two-dimensional sonohysterography and X-ray hysterosalpingography. J Ultrasound Med 2001;20: 295-306.
- Sylvestre C, Child TJ, Tulandi T, Tan SL. A prospective study to evaluate the efficacy of two- and three-dimensional sonohysterography in women with intrauterine lesions. Fertil Steril 2003;79:1222-25.
- De Kroon CD, Louwe LA, Trimbos JB, Jansen FW. The clinical value of 3-dimensional saline infusion sonography in addition to 2-dimensional saline infusion sonography in women with abnormal uterine bleeding. J Ultrasound Med 2004; 23:1433-40.

- Ghate SV, Crockett MM, Boyd BK, Paulson EK. Sonohysterography: Do 3D reconstructed images provide additional value? AJR Am J Roentgenol 2008;190:227-33.
- Salim R, Lee C, Davies A, Jolaoso B, Ofuasia E, Jurkovic D. A comparative study of three-dimensional saline infusion sonohysterography and diagnostic hysteroscopy for the classification of submucous fibroids. Hum Reprod 2005;20: 253-57.
- 32. Lee C, Salim R, Ofili-Yebovi D, Yazbek J, Davies A, Jurkovic D. Reproducibility of the measurement of submucous fibroid protrusion into the uterine cavity using three-dimensional saline contrast sonohysterography. Ultrasound Obstet Gynecol 2006;28:837-41.
- 33. Leone FP, Bignardi T, Marciante C, Ferrazzi E. Sonohysterography in the preoperative grading of submucous myomas: Considerations on three-dimensional methodology. Ultrasound Obstet Gynecol 2007;29:717-18.
- Muniz CJ, Fleischer AC, Donnelly EF, Mazer MJ. Threedimensional color Doppler sonography and uterine artery arteriography of fibroids: Assessment of changes in vascularity before and after embolization. J Ultrasound Med. 2002;21: 129-33.
- 35. Gruboeck K, Jurkovic D, Lawton F, Savvas M, Tailor A, Campbell S. The diagnostic value of endometrial thickness and volume measurements by three-dimensional ultrasound in patients with postmenopausal bleeding. Ultrasound Obstet Gynecol 1996;8:272-76.
- 36. Bonilla-Musoles F, Raga F, Osborne NG, Blanes J, Coelho F. Three-dimensional hysterosonography for the study of endometrial tumors: Comparison with conventional transvaginal sonography, hysterosalpingography, and hysteroscopy. Gynecol Oncol 1997;65:245-52.
- Su MT, Su RM, Yue CT, Chou CY, Hsu CC, Chang FM. Threedimensional transvaginal ultrasound provides clearer delineation of myometrial invasion in a patient with endometrial cancer and uterine leiomyoma. Ultrasound Obstet Gynecol 2003;22: 434-36.
- Kurjak A, Kupesic S, Sparac V, Bekavac I. Preoperative evaluation of pelvic tumors by Doppler and three-dimensional sonography. J Ultrasound Med. 2001;20:829-40.
- Mansour GM, El-Lamie IK, El-Kady MA, El-Mekkawi SF, Laban M, Abou-Gabal AI. Endometrial volume as predictor of malignancy in women with postmenopausal bleeding. Int J Gynaecol Obstet 2007;99:206-10.
- Odeh M, Vainerovsky I, Grinin V, Kais M, Ophir E, Bornstein J. Three-dimensional endometrial volume and 3-dimensional power Doppler analysis in predicting endometrial carcinoma and hyperplasia. Gynecol Oncol 2007;106:348-53.
- Mercé LT, Alcázar JL, López C, et al. Clinical usefulness of 3-dimensional sonography and power Doppler angiography for diagnosis of endometrial carcinoma. J Ultrasound Med 2007;26:1279-87.
- 42. Nieves-Lugo L, Blanch R, Abad M, Lilue M, Gómez C, Colmenter L, Alcázar JL. Uterine carcinosarcoma arising from an endometrial polyp: Assessment by 3-dimensional power Doppler angiography and positron emission tomography/ computed tomography. J Ultrasound Med. 2006;25:675-78.